

CHOLEDOCHAL CYST DIAGNOSTIC AND OPERATIVE CHALLENGE

Sami Mahjoub Taha¹, Abd Elazeez Sedeeg², Ahamed. M. Ibn ouf², Gamal Mustafa¹

1.General surgeon, U of G –Faculty of Medicine –Department of Surgery

2.Surgeon of gastroenterology, University of Omdurman- Faculty of Medicine – Department of Surgery

Correspondent author :

Sami Mahjoub Taha –U of G –Faculty of Medicine –Department of Surgery – mail samimahj@gmail.com

Introduction :

The variations in the morphological characteristics of the extra-hepatic biliary system are numerous. It has been stated that the extra-hepatic biliary system has more anomalies in one cubic centimeter of the space around the region of the cystic duct than any other part of the body ^(1,2).

The incidence of congenital anomalies of the extra-hepatic biliary system varies between 0.58% and 47.2% ⁽³⁾. One such rare anomaly is Choledochal cyst (CDC), also known as congenital common bile duct cyst (BDC), is a rare type of bile duct cyst of uncertain origin. The majority of cases reported are young women and children of Asian descent. In North America, its incidence is estimated to be 1/150 000⁽²⁾, but it is increasing in Western adults. The most common symptoms of CDC are abdominal pain, jaundice and abdominal mass.⁽⁴⁾

Case Report :

A female of 16years, referred for specialized surgical intervention .Two months prior to the referral time she was diagnosed as chronic calculus cholecystitis,the diagnosis depend on the clinical features and abdominal ultrasound which revealed gall bladder stones and thick wall gall bladder. She underwent laparoscopic cholecystectomy which was converted to open cholecystectomy .The Intraoperative findings were normal gall bladder (GB), deep GB–like structure connected to the common hepatic duct. Open Cholecystectomy was done, and the Postoperative period was smooth apart of mild right hypochondrial pain . At arrival she was ill, pale ,dehydrated & jaundiced .Pulse 120/ m ,BP120/70mmHg, RR 20/min ,temperature 37.5 C .There was right subcostal scar & four small scars (laparoscopic cholecystectomy) .There was right side gurdening and tenderness .No ascities .

Investigations revealed normal hemoglobin and Platelets, TWBCS 17000/cm³ .Urine analysis was clear . Renal function tests were normal .Serum bilirubin 3.3mg/dl (conjugated 1.8 mg/dl) , Alkaline phosphatase 372 IU/L,liver enzymes and coagulation profile were normal. .Ultrasound showed , enlarged liver with multiple cystic areas ,connecting with dilated intrahepatic bile ducts , features of Choledochal cyst type 4 ,with biloma ?Caroli's Disease , free intraperiotneal fluid collection . MRCP revealed ,large subphrenic collection which was pushing the right lobe of the liver downward and medially, right and left hepatic ducts were dilated and the common bile duct and common hepatic duct both were dilated .Figure(1)

Figure (1): U/S scan



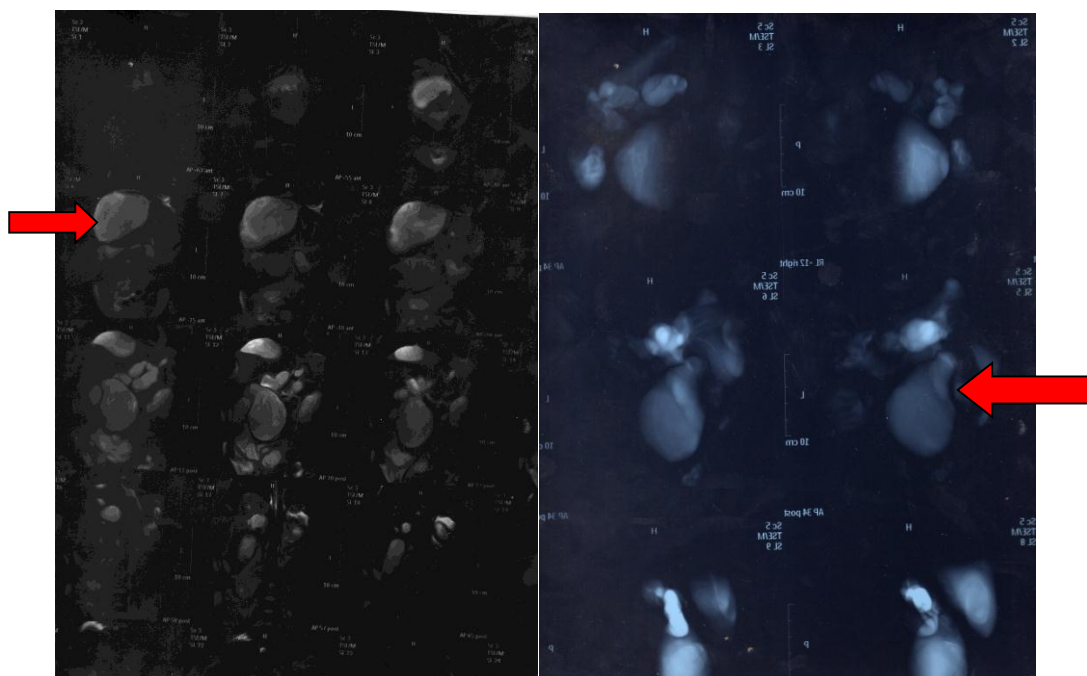

She was planned for LAPAROTOMY .We found a fusiform type1 Choledochal cyst at the level of supraduodenal part of the common bile duct (Figure 2) about 10*12 cm and there were adhesions around the biliary system . Excision of the cyst (Figure 3) and Roux-en-y Hepaticojejunostomy was done . The histopathology was benign choledochal cyst .Uneventful post operative course. Postoperative cholangiogram was normal .

Figure(2)

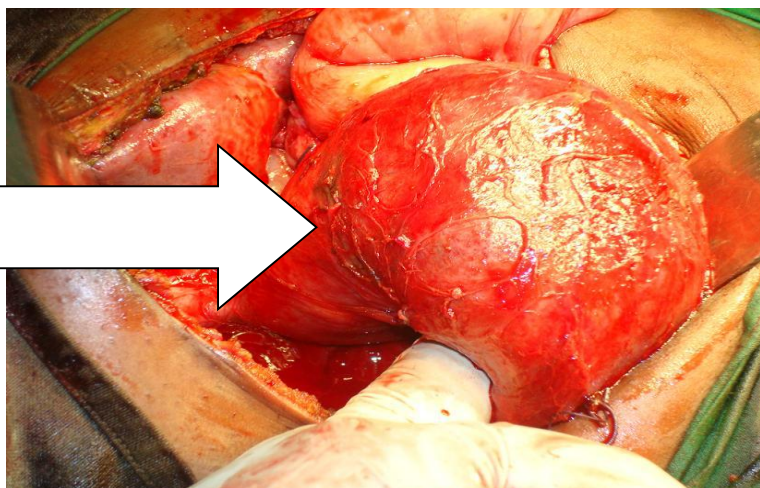

Figure (3)



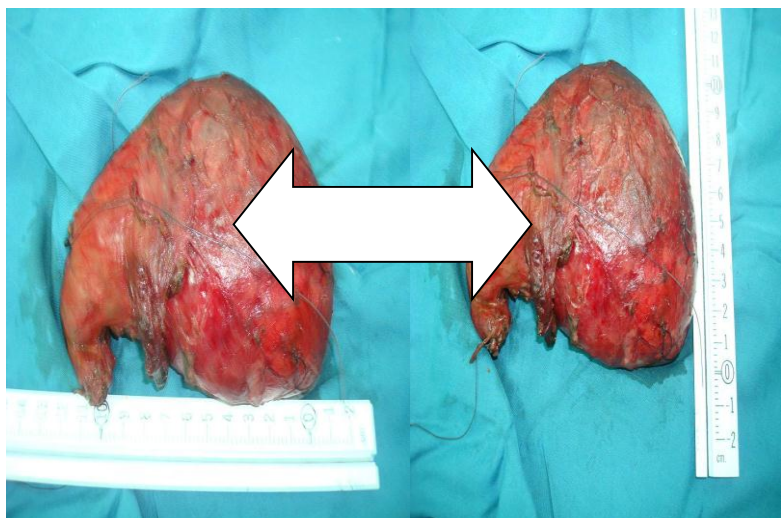

Discussion :

Choledochal cyst (CDC) is graded based on Todani's classification⁽⁵⁾ and can be divided into five types, which are anomalies in the intra- or extra-hepatic bile ducts, or both. CDC can be diagnosed based on percutaneous and endoscopic ultrasound or endoscopic retrograde cholangiopancreatography. Magnetic resonance cholangiography may also contribute to its diagnosis.⁽⁶⁾Type IV cysts are more commonly observed in adults than in children⁽⁷⁾, while type I cysts are more commonly observed in Asian patients

EDITORIAL

.Type III cyst, a cystic-like dilation of the terminal common bile duct, is rare^(8,9). In this case the diagnosis was initially missed, because they depended mainly on ultrasound and they neglected the clinical features (Young female, jaundice and right hypochondrial pain) which are pathognomic for Choledochal cyst.

Treatment of types I and IV cysts has undergone much change in the past years. Although McWhorter first described cyst excision and Hepaticojejunostomy in 1924, this surgery was initially abandoned because of multiple complications. Surgical strategies of cyst marsupialization and choledochoraphy failed because of significant mortality and morbidity^(10,11)

Subsequently, internal drainage of cysts via cystenterostomy became popular. Depending on anatomic proximity, cysts were incised and anastomosed to the duodenum or jejunum⁽¹²⁾ Although this operation resulted in periprocedural relief of symptoms, multiple complications resulted. Reflux of the enteric contents into the cyst and biliary tree resulted in recurrent ascending cholangitis. The site of anastomosis was also prone to stricture formation, resulting in obstruction, bile stasis, stone formation and recurrent cholangitis. Most importantly, surgeons found that leaving the cyst intact carried a significant risk of malignant transformation^(13,14) The overall success rate of internal drainage procedures is 30%, the risk of postoperative malignancy is 30%, the mortality rate is 11%, and more than half who undergo this procedure require re-operation^(15,16) Therefore, internal drainage is currently thought to be a dangerous and incomplete treatment of CDC⁽¹⁵⁾

Instead, surgeons favour complete cyst excision and hepaticoenterostomy. If left in situ, the risk of cancer in the retained cyst is as high as 50% and occurs 15 years earlier than primary cancer. Therefore, the cyst should be excised completely from the hepatic hilum to the pancreatic duct^(17,18) The hepaticoenterostomy can either be a hepaticoduodenostomy or a Roux-en-Y Hepaticojejunostomy (RYHJ). The success rate of RYHJ has been shown to be as high as 92%. This procedure has a reported complication rate of 7%, compared with a complication rate of 42% with hepaticoduodenostomy⁽¹⁹⁾ Hepaticoduodenostomy carries with it the risk of bilious gastric reflux, gastritis and esophagitis, ulceration and malignant disease. Furthermore, Todani and colleagues reverted from advocating hepaticoduodenostomy as the procedure of choice when they discovered a patient with hilar adenocarcinoma after excision. They hypothesized that the reflux of bile and active pancreatic enzymes from the duodenum can irritate the hilar epithelium and lead to malignant transformation⁽²⁰⁾ Many surgeons recommend end-to-end RYHJ to avoid the formation of a long blind pouch, which can result in bile stasis, reflux, cholangitis and stone formation⁽¹⁹⁾ Authors also recommend creating a wide stoma at the hepatic hilum by extending the incisions up the lateral walls of the hepatic ducts to allow free drainage and avoid anastomotic stricture. The minimum diameter of the stoma has been suggested to be 3 cm.5 After cyst excision and hepaticoenterostomy, patients symptoms improve, intrahepatic duct dilations decompress and hepatic fibrosis and varices regress⁽²⁰⁾ The complications of cystenterostomy and benefits of cyst excision and hepaticoenterostomy are both so substantial that surgeons now recommend revision of previous internal drainage procedures even for patients with no symptoms or complications⁽²¹⁾

In conclusion diagnosis of Choledochal cyst depends on the clinical triad (Young female, jaundice and right hypochondrial pain) and then diagnosis should be confirmed by abdominal ultrasound and the best modality of surgery is total excision of the diseased bile duct with reconstruction by Roux-en-Y choledochojejunostomy.

References :

1. Robin kaushik MS, Attri AKMS. Hepaticocystic Duct-A Case Report. *The International Journal of Surgery*. 2005;21:1528–8242.
2. Walia HS, Abraham TK, Baraka A. Gallbladder Interposition: A Rare Anomaly of the Extrahepatic Ducts. *Int Surg*. 1986;71:117–21. [PubMed]
3. Lamah M, Dickson GH. Congenital anatomical abnormalities of the extrahepatic biliary duct: a personal audit. *Surg Radiol Anat*. 1999;21:325–7. doi: 10.1007/BF01631333. [PubMed]
4. Lamah M, Karanjia ND, Dickson GH. Anatomical variations of the Extrahepatic Biliary Tree; Review of the World Literature. *Clin Anat*. 2001;14:167–72. doi: 10.1002/ca.1028. [PubMed]
5. odani T, Watanabe Y, Narusue M, Tabuchi K, Okajima K. Congenital bile duct cysts: Classification, operative procedures, and review of thirty-seven cases including cancer arising from choledochal cyst. *Am J Surg*. 1977;134:263–269. [PubMed]
6. Wiseman K, Buczkowski AK, Chung SW, Francoeur J, Schaeffer D, Scudamore CH. Epidemiology, presentation, diagnosis, and outcomes of choledochal cysts in adults in an urban environment. *Am J Surg*. 2005;189:527–531; discussion 531. [PubMed]
7. Söreide K, Körner H, Havnen J, Söreide JA. Bile duct cysts in adults. *Br J Surg*. 2004;91:1538–1548. [PubMed]
8. Akaraviputh T, Boonnuch W, Watanapa P, Lert-Akayamanee N, Lohsiriwat D. Surgical management of adult choledochal cysts. *J Med Assoc Thai*. 2005;88:939–943. [PubMed]
9. Adamek HE, Schilling D, Weitz M, Riemann JF. Choledochocoele imaged with magnetic resonance cholangiography. *Am J Gastroenterol*. 2000;95:1082–1083. [PubMed]
10. Jordan PH Jr, Goss JA Jr, Rosenberg WR, Woods KL. Some considerations for management of choledochal cysts. *Am J Surg*. 2004;187:790–795. [PubMed]
11. Karrer FM, Hall RJ, Stewart BA, Lilly JR. Congenital biliary tract disease. *Surg Clin North Am*. 1990;70:1403–1418. [PubMed]
12. asai M, Asakura Y, Tamia Y. Surgical treatment of choledochal cyst. *Ann Surg*. 1970;172:844–51. [PMC free article] [PubMed]
13. Daniel DS. Choledochal cyst: report of a case. *Ann Surg*. 1962;155:902–5. [PMC free article]

EDITORIAL

[PubMed]

14. Tsuchiya R, Harada N, Ito T, et al. Malignant tumors in choledochal cysts. *Ann Surg.* 1977;186:22–8. [PMC free article] [PubMed]
15. Watanabe Y, Toki A, Todani T. Bile duct cancer developed after cyst excision for choledochal cyst. *J Hepatobiliary Pancreat Surg.* 1999;6:207–12. [PubMed]
16. Tao KS, Lu YG, Wang T, et al. Procedure for congenital choledochal cysts and curative effect analysis in adults. *Hepatobiliary Pancreat Dis Int.* 2002;1:442–5. [PubMed]
17. Saing H, Han H, Chen KL. Early and late results of excision of choledochal cyst. *J Pediatr Surg.* 1997;32:1563–6. [PubMed]
18. Gardikis S, Antypas S, Kambouri K, et al. The Roux-en-Y procedure in congenital hepatobiliary disorders. *Rom J Gastroenterol.* 2005;14:135–40. [PubMed]
19. Yoshikane H, Hashimoto S, Hidano H. Multiple early bile duct carcinoma associated with congenital choledochal cyst. *J Gastroenterol.* 1998;33:454–7. [PubMed]
20. Todani T, Watanabe Y, Toki A, et al. Reoperation for congenital choledochal cyst. *Ann Surg.* 1988;207:142–7. [PMC free article] [PubMed]
21. Fieber SS, Nance FC. Choledochal cyst and neoplasm: a comprehensive review of 106 cases and presentation of two original cases. *Am Surg.* 1997;63:982–7. [PubMed]